

HISTOPATHOLOGICAL CHANGES IN THE GILLS OF CHANNA GACHUA, AN AIR BREATHING TELEOST AFTER SHORT TERM EXPOSURE OF HOSTATHION

JEEBU KUMAR JHA*, RANJANA, PANKAJ KUMAR AND A. P. MISHRA

primary and secondary gill lamellae.

Department of Zoology, B. R. A. Bihar University Muzaffarpur - 842 001 (Bihar) e-mail: Jeebujha007@gmail.com

KEYWORDS

ABSTRACT

Gills Effect Hostathion Histopathology

Received on : 17.11.2013

Accepted on : 24.06.2014

*Corresponding author

INTRODUCTION

Fish live in intimate contact with the surrounding water through their gills (Pratap *et al.*, 1989) whose surface comprises over half of the body surface area (Wood and Soivio, 1991). Only a few micron of delicate gill epithelium separate the internal environment of the fish from a continuously flowing external environment (Wood and Soivio 1991). Thus, it makes the fish very suceptible to aquatic pollutants.

The gradual accumulation of toxic material in water due to run-off from the agricultural land containing insecticides, pesticides, herbicides etc. Dutta et al., 1996 have demonstrated the effect of several heavy metals seriously damage the gills of teleostean fish. Hemalatha and Banerjee, 1997 (a), 1997 (b) have studied the toxic impact of the trace element zinc chloride (ZnCl₂) on the gills and acessory respiratory organs of Heteropneustes fossilis. Parashar and Banerjee, 2002, have studied the toxico-pathological impact of lead nitrate on the gills of air breathing catfish Heteropneustes fossilis. Organophosphates are considered highly toxic to many acquatic species (Qin and Dong, 2004 and Velmurugan et al., 2009). Prashanth et al., 2011, studied the effect of sodium cyanide on behaviour and respiratory surveillance in Labeo rohita (Ham). Pandey Govind et al., 2011 have studied the detergent toxicity on the gill of Puntius ticto. In 2012, Rani and Venkataraman reported the effect of malathion on the gills of G.giuris (Ham). However, almost no studies are available on the toxic impact of hostathion, an organophosphate compound on the gills of an air breathing teleost *Channa gachua*. Generally this compound is used to control pests but knowledge about its impact on the fish gill is still scanty. Therefore, in the present study efforts have been made to examine the toxicity of hostathion on the gills of *Channa gachua*.

MATERIALS AND METHODS

Gills are the prime organs for gaseous exchange and perform several other physiological functions including

osmoregulation and excretion. Harmful effects of several insecticide on the gill histomorphology are well known.

In this paper the effects of a commonly used insecticides on the gills of C.gachua is demonstrated. Channa gachua,

a freshwater teleost was exposed to a broad spectrum organophosphate insecticide hostathion for 24, 48, 72 and 96h at 0.25, 0.30, 0.35 and 0.40ppm. 96h LC_{50} value was determined. The histological sections of gills of snake

headed air breathing teleost examined under light microscope showed severe structural alterations like mucus

cells hyperplasia, buldging of taste buds, formation of interlamellar bridge and sub epithelial spaces in the

Healthy specimens of *Channa gachua* (32.0 to 41.0g body weight, 13.0 - 16.0 cm in length) were collected from the water resources in the vicinity of district Samastipur (Bihar) with the help of fisherman and brought to fish laboratory B. R. A. Bihar University, Muzaffarpur in earthen pots where, fish were washed with KMnO₄ (0.05mg/L) to remove dermal infections. After proper washing with several changes of water the fish were acclimated in clean tap water under normal laboratory condition between 27°C to 30°C for 15 days. They were fed with commercial fish food (fish tone) and chopped earthworm on alternate days and water was renewed after every 24hrs, to eliminate faecal matter and unconsumed food. However, feeding was stopped 24hrs. Prior to the commencement of the experiment.

Prior to the bio-assay test, 96hr median lethal concentration (96h LC_{50}) of hostathion, an organophosphate compound (Bayer crop science limited factory, Gujrat, India; 40% EC) was estimated by standard log-probit method (Sprague, 1976).

Five groups of 10 fish each were exposed to 0.4 ppm (96h LC_{50} value) of hostathion. Each group was exposed separately to 20 L of hostathion solution, prepared in tap water (having

dissolved O_2 7.2 + 0.66 mL/L, pH 7.51 + 0.20, water hardness 34.2 mg/L and water temperature 25°C + 2°C). Five separate battery jars containing 20 L of fresh tap water having 6 fish in each were used as control.

After the exposure period of 24h, 48h, 72h and 96h, five fish each from the respective experimental, as well as control jars were dissected and the entire gill from both the sides of the fish were taken out and were fixed in 10% neutral formalin, aqueous bouin's fluid and zenker helly's fluid. 6 μ m paraffin sections were stained with Harris haemotoxylin and Eosin (H&E) for routine histopathological analysis.

RESULTS

The gill is composed of two parts gill head and gill filaments. The gill head is covered over by a thick tissue composed of mucus glands, taste buds, and connective tissue. The gill head contains bony part of gill arch and gill rackers. The surface epithelium of gill arch showing parallel arrangement of epithelial cells having mucus pores. Examination of thin sections of gill arch of *Channa gachua* (Control) showing four pairs of typical teleostean gill arches bearing two rows of primary gill filaments. Each gill filament bears a series of alternately arranged semicircular secondary lamellae on both sides Fig. 1. The surface of gill lamella is lined by a thin layer of simple squamous epithelium which rests on basement membrane covering the pillar Cell-blood channel system and which constitutes the main vascular area of the gills Fig. 2.

Gills of *Channa gachua* exposed to hostathion solution exhibited varying degree of damage in sublethal concentration (< 0.4 ppm) after 48 hrs. Mucus cell hyperplasia was generally more pronounced towards the proximal end of the filament. After 96h of exposure, hyperplasia of epithelial cells resulted in the fusion of many lamellae Fig. 3.

In 0.35 ppm exposure up to 96h the mucus cells buldged outward and become enlarged. Some lamellae appeared thickened and retracted while some get reduced and subepithelial space developed Fig. 4.

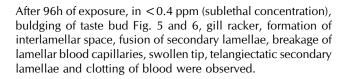

DISCUSSION

Gills have an extensive surface area and minimal diffusion distance between dissolved O2 and blood capillary for efficient gaseous exchange. However, fish gills are marvelously equipped with a defense mechanism working against the environmental irritants which essentially is the mucus cell. The mucus cells react instantaneously to the pollutants and secrete copious mucus to form a thick protective layer over the entire exposed surface. According to Part and Lock; 1983, the mucus layer creates a microenvironment that may act as an ion trap, concentrating trace elements in the water. The histomorphological response of the gills of fish exposed to ambient insecticides (including metal salts) is often manifested by a prominent increase in the density of its mucus cells (Baker, 1969; Cardeilhac et al., 1979; Matey, 1984; wise et al., 1987; Dutta, 1997). The large amount of mucous secretion acts as a defence mechanism against several toxic substances (Mc. Donald, 1983; Handy and Eddy, 1991; Mazon etal., 1999). The regular elimination of mucous layer from the gill surface into aquatic media helps to remove the bound pathogens, toxicants and foreign matters (Powell et al., 1992) which remain stick to the gills. Peuranen et al., 1994 noticed that the gill microenvironment differs considerably from that of the surrounding body and water causing deposition of metals on the gill surface (Playle and Wood, 1989).

Due to hostathion intoxication the gill epithelium was completely separated from the basement membrane and pillar cells and there was a swelling of the secondary lamellae and dilation of the vessels. The pillar cell nucleus showed necrosis and vacuolation in the secondary gill epithelium. The disorganised fusion in secondary gill epithelium was prominently observed after exposure of the toxicants.

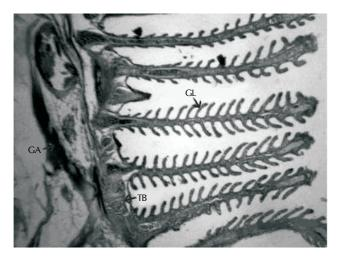

Figure 1: part of control gill showing structural or gananization. Note the gill lamella (GL), trastebud (TB) and gill arch (GA). H/E x 100

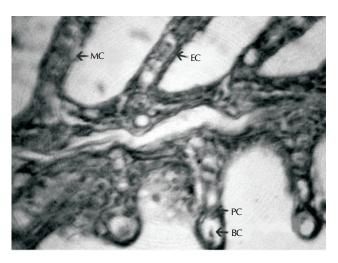

Figure 2: Magnifed view of the gill of control fish showing mucous cell (PC), blood channel (BC) and epithelial cell (EC). H/E x400

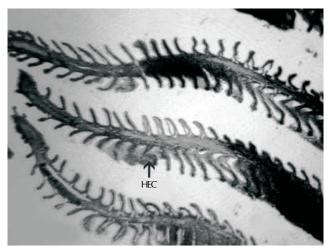

Figure 3: A part of hostathion treated gill showing hyperplasia of epithelial cell (HEC) lining the secondary lamella. H/E x150

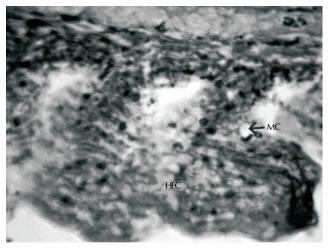

Figure 5: Epithelial cells showing fusion and hyperplasia (HEC) along with enlarged mucous cell (MC) of secondary lamella. H/E x 520

Histopathological change in the gill of Labeo rohita was reported by Vijaya Lakashmi and Tilak, 1996 after exposure of the fish to organophosphate pesticide monocrotophos. According to their investigation epithelial proliferation, congestion of blood vessel and hyperplasia of mucus cells was reported in the gills. The similar changes were also observed by Kumaraguru et al., 1982; Velmurugan et al., 2009; Rani and Venkataramana, 2012. The structural alterations in the gill morphology had been categorised by Dutta et al. (1996) into two groups: (1) the insecticides causing necrosis and rupture of the branchial epithelium. These changes are dose dependent and often reported under lethal conditions. The death of branchial cells and their rupture usually develops either by autolysis or by rapid lysis caused by the direct action of toxicants on the cells' constituents (Abel, 1976) and (2) branchial defence response achieved by mucus hyper secretion, epithelial lifting, swelling, hyperplasia and lamellar fusion

It is well established that secondary gill lamellae play an important role in the transport of respiratory gases. The damage

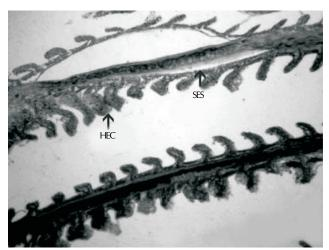

Figure 4: Gill showing sub epithelial space (SES) and hyperplasia of epithelial cells (HEC) after 96 hrs exposure of hostathion. H/E x150

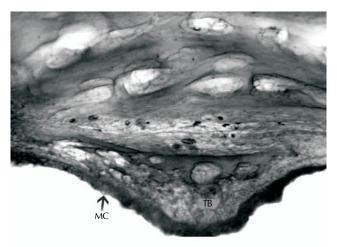

Figure 6: Section of gill arch showing bulged taste bud (TB) and Mucous cell (MC) after 96 hrs of exposure. H/E x 300 $\,$

done to the lamellae might have reduced the O_2 transport which in turn would have influence the metabolic system of the fish. The accumulation of the pesticide on gill imitated the elevation of mucus secretion and decreased ventilation which ultimately decreased the O_2 uptake through gills. The similar observation was reported by Bradbury et *al.*, 1987; Bradbury and Coats, 1989 and Prashanth et *al.*, 2011. Wannee et *al.*, 2002 was observed the epithelial lifting and aneurysn in the *Nile tilapia*, *Oreochromis niloticus* under exposure to glyphosate for 96h. The enlargement of chloride secreting cells and their nuclei supports the above assumption.

The periodic secretion of mucus might be one of the important means for elimination of toxicants from the surface of gills. This finding also match with the observation of Pandey Govind *et al.*, 2011. Witters *et al.*, 1990 observed that complexion with organic material lowers the harmful effect of toxicants on the gill surface. Arillo and Melodia, 1990 stated that some components of mucus probably the protein bound sulphydryl groups, have a deep toxifying function against ambient toxins. One of the prominent phenomenon that has been observed

in present investigation was the fusion of secondary lamella. This was due to counter stress and may also be due to transformation of electrically charged properties of the epithelial cells which favour adhesion between the cells of two neighbouring secondary lamellae. The fusion of secondary lamellae causing a drastic reduction in the respiratory surface area. Several other toxicants are also known to induce fusion of secondary lamella of gills (Leino et al., 1987; Dutta et al., 1996; Parashar and Banerjee, 2002, Wendelaar Bonga, 1997). Hence it is reasonable to conclude that hostathion intoxication caused severe aerobic stress in Channa gachua. Collapsing of slimy protective covering that fails to prevent the penetration of insecticide. This leads to various degrees of wear and tear, which causes damage to thin protective device of the gill epithelium of Channa gachua. The other changes in the gill epithelium that occurred after the exposure to hostathion includes the separation of respiratory epithelium from basement membrane that increases the thickness of secondary lamella as similar to the findings of Karlsson-Norrgren et al., 1985; Parashar and Banerjee, 2002. The increasing thickness of SL decrease the diffusion capacity, it might be to form an additional barrier to prevent the entering of insecticides dissolved in water. Identical lifting of the respiratory epithelium of the SL of the gills and/or ARO has also been observed in *H. fossilis* subjected to desiccation stress (Parashar and Banerjee, 1999b; 1999c) and Lead nitrate exposure (Parashar and Banerjee, 1999a).

REFERENCES

Abel, P. D. 1976. Toxic action of several lethal concentrations of an ionic detergent on the gills of the brown trout (SL). *J. Fish Biol.* 9: 442-446.

Arillo, A. and Melodia, F. 1990. Protective effect of fish mucus against Cr(VI) pollution. *Chemosphere*. 20: 397-402.

Baker, J. T. P. 1969. Histological and electron microscopical observations on copper poisoning in the winter flounder (*Pseudopleuronectes americanus*) J. Fish. Res. Board. Can. **26:** 2785 - 2793.

Bradbury, S. P. and Coats, J. R. 1989. Comparative toxicology of the pyrethroid insecticide. *Revi. Environ. Contam. Toxicol.* 108: 133-177.

Bradbury, S. P., James, M. M. and Joel Loats, R. 1987. Physiological response of rainbow trout (*Salmo gairdeneri*) to acute fenvalerate intoxication. *J. Pest. Biochem. Physiol.* 27: 275-288.

Cardeilhac, P. T., Simpson, C. P., Loverlock, R. L., Yosha, S. E., Calderwood, H. W. and Gudat, J. C. 1979. Failure of osmoregulation with apparent potassium intoxication in marine teleosts : primary toxic effect of copper. *Aquaculture*. **17**: 231-239.

Dutta, H. M. 1997. A composite approach for evaluation of the effect of pesticides on fish. In Fish morphology : Horizon of new research (Munshi, J. S. D., H. M. Dutta Eds.) *Science Publisher Inc., USA*. pp. 249-277.

Dutta, H. M., Munshi, J. S. D., Roy, P. K., Singh, N. K., Adhikari, S. and Killius, J. 1996. Ultrastructural changes in the respiratory lamellae of the catfish *Heteropneustes fossilis* after sublethal exposure of malathion. *Environ. Pollut.* **3:** 329-341.

Handy, R. D. and Eddy, F. B. 1991. The absence of mucous on the secondary lamellae of unstressed rainbow trout, *Oncorhynchus mykiss. J. Fish Biol.* 38: 153-155.

Hemalatha, S. and Banerjee, T. K. 1997a. Histopathological analysis

of sublethal toxicity of zinc chloride to the respiratory organs of the air breathing catfish *Heteropneustes fossilis* (Bloch). *Biol. Res.* **30:** 11-21.

Hemalatha, S. and Banerjee, T. K. 1997 b. Histopathological analysis of acute toxicity of zinc chloride to the respiratory organs of the air breathing catfish *Heteropneustes fossilis (Bloch)Vet. Arhiv.* 67: 11-24.

Karlsson-Norrgren, L., Runn, P., Haux, C. and Forlin, L. 1985. Cadmium induced changes in gill morphology of zebra fish, *Brachydanio rerio* (Hamilton-Buchanan), and rainbow trout, *Salmo gairdneri* (Richardson). *J. Fish Biol.* 27: 81-95.

Kumaraguru, A. K., Beamish, F. W. H. and Ferguson, H. W. 1982. Direct and circulatory paths of permethrin causing histopathological changes in the gills of rainbow trout. J. Fish. Biol. 29: 87-90.

Leino, R. L., Wilkinson, P. and Anderson, D. G. 1987. Histopathological changes in the gills of pearl dace, *Semotilus* margarita, and fathead minnows, *Pimephales promleas*, from experimentally acidified lakes. *Ca., J. Fish. Aqua. Sci.* **44**: 216-234.

Matey, V. E. 1984: Comparative analysis of the gill epithelium ultrastructure in the perch, *Perca fluviatillis*, from basins with different composition. *Tsitologiya*. pp. 768-772.

Mazon, A. F., Cerqueira, C. C. C., Monteriro, E. A. S. and Fernandes, M. N. 1999. Acute copper exposure in freshwater fish : Morphological and physiological effects. *In : Biology of Tropical Fishes, (Val, A. L., Almieidaval, V. M. F., Eds.) INPA, Manaus.* pp. 263-275.

Mc Donald, D. G. 1983. The effect of H⁺ upon the gills of freshwater fish. *Can. J. Zool.* 65: 691-703.

Pandey Govind., Varsha, J., Mishra, K. D. and Madhuri, S. 2011. Linear alkyl benzene sulphonate, a detergent induced toxicity on the gill of *Puntius ticto fish. I.R.J.P.* 2(10): 76-78.

Prashanth, M. S., Sayeswara, H. A. and Goudar, M. A. 2011. Effect of

sodium cyanide on behaviour and respiratory surveillance in freshwater fish, *Labeo rohita* (Ham). *Recent Res. in Sc. and Tech.*, **3(2):** 24-30

Parashar, R. S. and Banerjee, T. K. 2002. Toxic impact of lethal concentration of lead nitrate on the gills of air breathing catfish *Heteropneustes fossilis* (Bloch). *Vet. Arhiv.* **72:** 167-183.

Parashar, R. S. and Banerjee, T. K. 1999b. Response of the aerial respiratory organs of the air breathing catfish *Heteropneustes fossilis* (Bloch) to extreme stress of desiccation. *Vet. Arhiv.* **69**: 63-68.

Parashar, R. S. and Banerjee, T. K. 1999a. Histopathological analysis of sublethal toxicity induced by lead nitrate to the accessory respiratory organs of the air-breathing teleost, *Heteropneustes fossilis* (Bloch) Pol. Arch. Hydrobiol. **46:** 194-205.

Parashar, R. S. and Banerjee, T. K. 1999C. Response of the gills of the air-breathing catfish *Heteropaneustes fossilis* (Bloch) to acute stress of dessication. *J. Exp. Zool. India.* 2: 169-174.

Part, P. and Lock, R. A. C. 1983. Diffusion of calcium, cadmium and mercury in mucous solution from rainbow trout. *Comp. Biochem. Physiol.* 76: 259-263.

Peuranen, S., Vuorinen, P. J., Vuorinen, M. and Hollender, A. 1994. The effect of iron, humic acids and low pH on the gills and physiology of brown trout (*Salmo trutta*). *Ann. Zool. Fennici.* **31:** 389-396.

Playle, R. and wood, C. M. 1989. Water chemistry changes in the

gill microenvironment of rainbow trout : experimental observations and theory. J. comp. Physiol. B. **159:** 527-537.

Powell, M. D. Speare, D. J. and Burka, J. F. 1992. Fixation of mucus on rainbow trout (*Onchorhynchus mykiss*, Walbaum) gills for light and electron microscopy. J. Fish Biol. **41**: 813-824.

Pratap, H. B., Fu, H., Lock, R. A. C. and Bonga, S. E. 1989. Effect of water borne and dietary cadmium on plasma ions of the teleost.

Oreochromis mossambicus in relation to water calcium levels. Arch. Environ. Contam. Toxicol. **18:** 568-575.

Qin, J. G. and Dong, P. 2004. Acute toxicity of trichlorfon to juvenile yabby *Cherax destructor* (Clark) and selected zooplankton species. *Aquacult. Res.* **35:** 1104-1107.

Rani, S. and Venkataramana, G. V. 2010. Effects of theorganophosphorous mala thion on the branchial gills of a freshwater fish *Glossogobius giuris (Ham)., I. J.S.N.* **3(2):** 324-330.

Sprague, J. B. 1976. Current status of sublethal tests of pollutants on aquatic organisms. *J. Fish. Res. Bd. Can.* 33: 1988-1992.

Velmurugan, G., Selvanayagam, M., Cergiz, E. I. and Unlu, E. 2009. Histopathological changes in the gill and liver tissues of freshwater fish, *Cirrhinus mrigala* exposed to dichlorvos. *Braz. Arcr. Biol. Technol.* **52(5):** 1291-1296.

Vijaya Lakshmi, S. and Tilak, K. S. 1996. Effect of pesticides on the gill morphology of *Labeo rohita*. J. Ecotoxicol. Environ. Monit. 6:

059-064.

Wannee, Jiraung Koorskul, Suchart Uptham, E., Maleeya, K., Somphong, S., Suksiri Vichasri-Grams and Prayad, P. 2002. Histopathological effects of roundup, a glyphosate herbicide, on Nile tilapia Oreochromis niloticus. Science Asia. 28: 121-127.

Wendelaar Bonga, S. E. 1997. The stress response in Fish. *Fish Physiol. Rev.* 77: 591-625.

Wise, M. L., Stiebel, C. L. and Grizzp, J. M. 1987. Acute toxicity to nitrofurazone to channel catfish, *Ictalurus punctatus* and goldfish *Carassius auratus. Bull. Environ. Contam. Toxicol.* pp. 42-46.

Witters, H. E., Van Puymbroeck, S., Vangenechten, J. H. D. and Vanderbrorght, O. L. J. 1990. The effect of humic substances on the toxicity of aluminium to adult rainbow trout *Onchorhynchus mykiss* (walbaum). *J. Fish. Bio.* **37:** 43-53.

Wood, C. M. and Soivio, A. 1991. Environmental effects on gill function : An introduction. pp.

.....From P. 924

be distinguished in the text and in the references by letter arranged alphabetically followed by the citation of the years eg.2004a, 2004b.

Standard abbreviations and units should be used, SI units are recommended. Abbreviations should be defined at first appearance and their use in the title and abstract should be avoided. Generic names of chemical should be used. Genus and species names should be typed in italics.

PROOFS AND REPRINTS

Page proofs will be sent by e-mail to the corresponding author. The corrected proofs should be returned to the Executive Editor within 7 days of receipt. The delay in sending the proofs may shift the paper to the next issue. Correspondence through e-mail will be preferred to avoid delay.

No gratis reprints are supplied. Authors have to purchase 25 or a multiple of it (as ordered) by paying the cost decided on the basis of number of printed pages. The paper will not be printed without proper payment of reprint cost in due time.

MEMBERSHIP OF THE JOURNAL

The individual membership is open only for students and authors. Others can become members of the journal by paying the institutional rates. The membership form should be neatly filled preferably in BLOCK letters. All the authors should become subscribers.

CORRESPONDENCE

Any correspondence regarding the manuscript should be made with Executive Editor to whom the paper has been submitted.

All correspondence regarding subscription, non-receipt of the issues etc. should be made with the managing editors.

REMITTANCES

All payments must be made by DD in the name of "The Bioscan" payable at Ranchi. Outstation cheques will not be accepted.

Address for correspondence

Dr. M. P. Sinha Executive Editor D-13, Harmu Housing Colony Ranchi - 834002, Jharkhand (India) e-mail: m psinha@yahoo.com

THE BIOSCAN : SUBSCRIPTION RATES				
		India (Rs.)	SAARC Countries	Other Countries
Individuals	One Year	1,000	2,000(I:C)	US \$200
	Life Member*	10,000		
Institutions	One Year	3,000	6,000(I:C)	US \$400
	Life Member*	30,000		

*Life Member will receive the journal for 15 years while other benefits will continue whole life

THE BIOSCAN : MEMBERSHIP FORM

Please enter my subscription for the above journal for the year
Name:
Address:
E-mail:
Payment Rs. : by DD / MD in favour of
THE BIOSCAN payable at Ranchi, No Dated Dated

NOTE: FOR MEMBERSHIP THE ABOVE INFORMATION CAN BE SENT ON SEPARATE SHEET